

MORPHOLOGICAL CHARACTERISTICS OF THE KIDNEYS ON THE 7TH, 14TH AND 21TH DAYS DURING THE PROLONGED PERIOD OF MODERATE BRAIN INJURY

Khuseynova Gulshan Khuseynovna Bukhara State Medical Institute, Department of Anatomy, Clinical Anatomy (OSTA)

Abstract

This article presents information about the results of scientific studies that allow to evaluate and study the morphological features of the kidneys of 3-month-old rats after moderately severe brain injuries. Morphological analysis of rat kidneys was performed on days 7,14 and 21 after brain injury.

Keywords: traumatic brain injury, kidneys, nephron, biopsy, Shumlyansky-Bowman's capsule, vascular glomerulus.

ЎРТАЧА ОҒИР ДАРАЖАДА БОШ МИЯ ШИКАСТЛАНИШИНИНГ УЗОҚЛАШИРИЛГАН ДАВРИДА 7-, 14- ВА 21- КУНИ БУЙРАКЛАРНИНГ МОРФОЛОГИК ХУСУСИЯТЛАРИ.

Хусейнова Гулшан Хусейновна. Бухоро давлат тиббиёт институти анатомия, клиник анатомия (ОХТА) кафедраси

Аннотация:

Ушбу мақолада ўртача оғир даражадаги бош миянинг шикастланиши оқибатида 3 ойлик каламушлар буйракларининг морфологик хусусиятларини баҳолаш ва ўрганиш мумкин бўлган илмий тадқиқотлар натижалари ҳақида маълумотлар келтирилган. Каламуш буйракларини морфологик таҳлили бош мия шикастланишдан кейинги 7-, 14, 21- кунларда ўтказилган.

Калит сўзлар: бош мия шикастланиши, буйраклар, нефрон, биоптат, Шумлянский-Боумен капсуласи, томирли коптокча.





МОРФОЛОГИЧЕСКАЯ ХАРАКТЕРИСТИКА ПОЧЕК НА 7-Й, 14-Й И 21-Й ДНИ В ТЕЧЕНИЕ ДЛИТЕЛЬНОГО ПЕРИОДА СРЕДНЕМЕРНОЙ ЧЕРЕПНО-МОЗГОВОЙ ТРАВМЫ.

Хусейнова Гулшан Хусейновна. Бухарский государственный медицинский институт, кафедра анатомии, клинической анатомии (ОХТА).

Резюме:

В данной статье представлены сведения о результатах научных исследований, позволяющих оценить и изучить морфологические особенности почек 3месячных крыс после средне - тяжолых травм головного мозга. Морфологический анализ почек крыс проводили на 7-е, 14-е и 21-и сутки после травмы головного мозга.

Ключевые слова: черепно-мозговая травма, почки, нефрон, биопсия, капсула Шумлянского-Боумена, сосудистый клубочек.

Abstract:

In our country, many targeted measures are being implemented to fundamentally improve the healthcare system and improve the quality of prompt and qualified medical care provided to the population [4,5,6,7,10,11,12,21]. At the same time, the issue of taking measures aimed at reducing the mortality rate, early diagnosis, prevention and treatment of the disease, the study of kidney complications, especially extra and intracranial complications after brain damage, which are considered to be problems of modern nephrology, remains an urgent problem [3,8,9,13,14,15,22]. Unfortunately, there is very little information in the available literature about the effect of different stages of brain damage on kidney morphology and function [1,2,16,17,18,19]. This situation calls for further research to determine the role of morphological changes in the kidneys as a result of brain injury.

Materials and Methods

Three-month-old white rats with an average weight of 150 g were obtained for this study. All laboratory animals were housed in a vivarium in plastic cages lined with wood chips at room temperature with a 12-h light-dark cycle, in accordance with laboratory animal care standards. The animals of the experimental group were divided into 2 groups, i.e., the first group included animals without spinal cord injury (control, n=5), and the second group (experimental n=5) included animals with mild



Website: https://wos.academiascience.org



spinal cord injury. In the study, mild spinal cord injury was induced in white rats in a specially designed model using the "traffic accident" method.

During this experiment, all animals suffered mild to severe injuries. After the injury, the surviving animals were transferred to a special plastic cage and observed until recovery of the post-traumatic condition.

For histopathological comparison between the control and experimental groups, white rat kidneys were isolated on days 7, 14 and 21 after spinal cord injury, and samples were taken and preparations were made to determine the morphological changes occurring in the kidney tissues. All preparations prepared using standard histological techniques were stained with hematoxylin and eosin.

Research Results:

From the macroscopic point of view , the kidneys of the 3-month-old white rats of the experimental group are red-brown and bean-shaped located in the lumbar region, covered with a smooth and shiny capsule from the outside, no pathological changes visible from the macroscopic side were observed . Only a slight swelling was found.

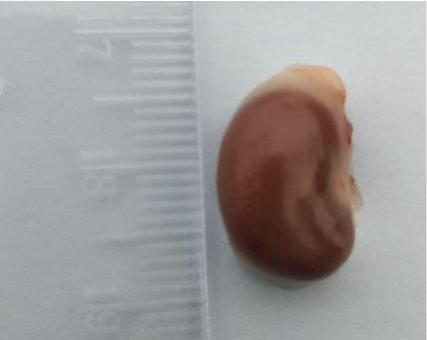

Figure 1. Renal morphometry in white rats 3 months after moderate to severe traumatic brain injury .

Histological examination showed that a number of specific changes in the structure of nephrons of rat kidneys were revealed on the 7th and 14th days after moderate brain damage . In this case, the basal layer of the kidney has retained its structure in the nephrons and is enlarged due to the expansion of the renal corpuscle, the vascular



Website:

https://wos.academiascience.org

WEB OF SCIENTIST: INTERNATIONAL SCIENTIFIC RESEARCH JOURNAL ISSN: 2776-0979, Volume 4, Issue 5, May, 2023

ball of the kidney, and the Shumlyansky-Bowman capsule. was determined. This situation indicates that the filtration processes in it have decreased.

The same time, changes were observed in the proximal and distal egray tubules of nephrons under the influence of moderately severe brain injury.

The experimental group received moderate brain damage Karyolysis of proximal and distal convoluted tubule cells in 3-month-old white rat kidneys and medullary nephrons, the presence of erythrocytes in the tubules, the presence of focal hemorrhage zones between the tubules, dimming of the venous blood vessels due to the erythrocyte mass , interstitial swelling between the tissues presence was noted.

The morphological and morphometric parameters of the kidneys of rats seven days after the moderately severe head injury were as follows: the absolute weight of the kidneys - from 714.12 mg to 1208.28 mg, the average weight - 920.78 \pm 44.9 mg; kidney length - from 15.5 mm to 20.02 mm, average length - 17.79 \pm 0.5 mm; width - from 6.24 mm to 10.9 mm, average width - 7.77 \pm 0.5 mm; thickness - from 6.1 mm to 9.243 mm, average thickness - 7.74 \pm 0.3 mm; it was noted that the volume of the kidney ranges from 383.89 mm³ to 803.46 mm³, the average is 554.1 \pm 34.89 mm³.

The area of kidney bodies is from 2179.3 μ m² to 2400.2 μ m², the average is 2294.19 ±21.1 μ m²; the area of the vascular ball - from 1776.4 μ m² to 2094.6 μ m², on average - 1915.28 ±24.0 μ m²; the area of the capsule cavity ranged from 315.41 μ m² to 379.35 μ m², the average value was equal to 351.53 ±5.5 μ m².

The diameter of the proximal convoluted tubules is from 26.51 μ m to 39.27 μ m, the average is 34.105±1.2 μ m, the diameter of the tubular space is from 16.98 μ m to 19.75 μ m, the average is 18.33± It was 0.3 μ m.

The diameter of the distal convoluted tubular tubules is from 26.54 μ m to 34.87 μ m, the average is 31.96±0.8 μ m, the diameter of the tubule cavity is from 15.56 μ m to 19.57 μ m, the average is 17, 03±0.4 μ m.

Fourteen days after moderately severe head injury, changes in the morphological and morphometric parameters of the kidneys of rats were as follows: the absolute weight of the kidneys - from 789.8 mg to 965.2 mg, the average weight - 865.58 ± 16.6 mg; kidney length - from 16.08 to 21.33 mm, average length - 18.31 ± 0.4 mm; width - from 6.24 mm to 8.55 mm, average - 7.42 ± 0.2 mm; thickness - from 6.19 mm to 8.78 mm, average thickness - 7.44 ± 0.2 mm; the volume of the kidney was from 421.03 mm ³ to 726.25 mm ³, the average was 531.34 ± 29.7 mm ³.



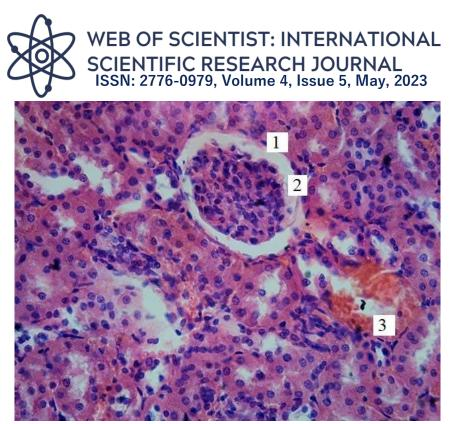

2 - picture. Cortical material of the kidneys of 3-month-old white rats with moderate brain injury of the study group (Stained with Hematoxylin-eosin. OK 10 x OB 40. 1-kidney ball, 2-Shumlyansky-Bowman capsule expansion, 3-focal hemorrhage zone)

The area of the kidney body is from 2018.2 μ m ² to 2316.83 μ m ², the average is 2178.32±23.0 μ m ²; the area of the vascular ball is from 1719 μ m ² to 1978 μ m ², the average value is 1831.62±24.1 μ m ²; it was determined that the area of the capsule cavity is 324.2 μ m ² to 345.2 μ m ², the average is 333.76±1.6 μ m ².

The diameter of the proximal convoluted tubules is from 29.4 μ m to 39.6 μ m, the average is 33.18±0.8 μ m, the diameter of the tubular space is from 14.2 μ m to 24.5 μ m, the average is 18, 01±0.7 μ m.

The diameter of the distal convoluted tubules is from 25.1 to 34.8 μ m, the average is 30.3 ± 0.8 μ m, the diameter of the tubular cavity is from 13.1 to 18.9 μ m, the average is 16 was 26±0.5 μ m.



WEB OF SCIENTIST: INTERNATIONAL SCIENTIFIC RESEARCH JOURNAL ISSN: 2776-0979, Volume 4, Issue 5, May, 2023

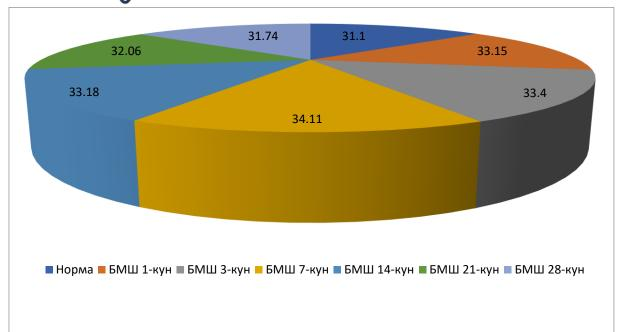

3 - picture. Comparative description of morphometric parameters of proximal and distal convoluted tubules in renal nephrons on the 1st, 3rd, 7th, 14th, 21st, 28th day after moderate brain injury.

Twenty-one days after a moderately severe head injury, the changes in the morphological and morphometric parameters of the kidneys of rats were as follows: the absolute weight of the kidneys - from 708.4mg to 965.3mg, the average weight - $852.85\pm26.2mg$; kidney length - from 14.82 to 20.68 mm, average length - 17.43 ± 0.6 mm; width - from 5.98 mm to 8.64 mm, average width - 7.312 ± 0.3 mm; thickness - from 5.6 mm to 8.82 mm, average thickness - 7.49 ± 0.3 mm; the volume of the kidney was from 334.65 mm ³ to 824.2 mm ³, the average was 510.39 ± 47.7 mm ³.

The area of the renal corpuscle is from 1923.5 μ m² to 2378.2 μ m², the average is 2129.23±43.6 μ m²; the area of the vascular ball - from 1633.4 μ m² to 1876.92 μ m², on average - 1768.06±23.7 μ m²; the area of the capsule cavity ranged from 310 μ m² to 379.54 μ m², the average was 327.201±5.3 μ m².

The diameter of the proximal convoluted tubules is from 27.44 μ m to 36.79 μ m, the average is 32.06±0.9 μ m, the diameter of the cavity of the convoluted tubules is from 16.16 μ m to 21 μ m, the average is 17 is 52±0.4 μ m.

The diameter of the distal convoluted tubules is from 25.12 μ m to 32.58 μ m, on average - 29.2±0.7 μ m, the diameter of the cavity of the convoluted tubules is from 13.59 μ m to 17.94 μ m, on average - was 15.42±0.4 μ m.





Morphometric the results of the analysis showed that on the 14th day after a moderately severe brain injury, the area of the renal corpuscle, the area of the kidney ball, the area of the Shumlyansky-Bowman capsule, the diameter of the proximal and distal convoluted tubules, and the diameter of the tubule space in the kidney nephrons were found to have increased to a critical level. From the 21st day, the trend of decreasing histomorphometric indicators in nephron elements was noted. Histologically, after moderately severe brain injury, obvious changes in renal nephron elements were detected, which was confirmed by histomorphometric parameters.

Summary:

Thus, as a result of macroscopic , histological and histomorphometric studies, moderate-severe brain damage of the experimental group received A number of morphological changes were detected in the kidneys of 3- month-old white rats . especially Maximal changes were obtained in the experimental group with moderately severe head injury significant changes were observed in the structure of kidney nephrons of white rats , and statistically significant differences were found in all studied indicators compared to the indicators of the control group of animals .

LITERATURE

- 1. Ataeva, M. A., & Baratova, M. (2021). Diagnosis of heart rhythm disorders at early stages of left ventricular remodeling. Central Asian Journal of Medical and Natural Science, 2(3), 107-112.
- 2. Khuseynova Gulshan Khuseynovna. (2022). ASSESSMENT OF MORPHOLOGICAL CHANGES IN THE KIDNEYS IN EASY DEGREE OF ACUTE PERIOD OF CRANIO-BRAIN INJURY. "ONLINE -CONFERENCES&Quot; PLATFORM, 307-308.
- 3. Gulshan Khuseynovna Khuseynova. (2021). EVALUATION OF MORPHOLOGICAL CHANGES OF THE KIDNEYS IN CEREBRAL TRAUMA . Journal of Natural Remedies, 22(1(2), 87-94.
- 4. Khuseynova, G. (2021). CHANGES IN THE BEHAVIOR OF RATS AFTER A CRANIOCEREBRAL INJURY. InterConf.
- Kh, K. G., & Sh, T. (2021). Zh. Morphological features of the kidneys in conditions of experimental traumatic brain injury. Problems of Biology and Medicine, (1), 125.





- 6. Kh, K. G., & Sh, T. (2020). Zh.//" Comparative characteristics of the morphometric parameters of the kidneys in different phases of traumatic brain injury.". Tibbietda yangi kun-2020, 2(1), 30.
- Kh, G. (2021). Khuseynova. Macroscopic and microscopic characteristics of kidneys of white unbored rats after severe cranial injury. The Doctor's Newsletter, (1), 98.
- 8. Murodova, M. M. (2020). THE IMPORTANCE OF EARLY DIAGNOSIS OF CHRONIC TONSILLITIS WITHOUT ANGINAIN CHILDREN. Новый день в медицине, (4), 358-360.
- 9. Mubinovna, M. M. (2022). ACUTE TONSILLOPHARINGITIS EARLY DIF DIAGNOSIS AND TREATMENT METHODS IN CHILDREN. Web of Scientist: International Scientific Research Journal, 3(10), 1066-1075.
- 10. Mubinovna, M. M. (2021). Etiological Aspects And Preventive Measures Against Chronic Tonsillitis In Children. The American Journal of Medical Sciences and Pharmaceutical Research, 3(06), 23-27.
- 11. Буллок, MR Лечение и прогнозирование тяжелой черепно-мозговой травмы / MR Bullock, RM Chesnut , GL Clifton // Brain Trauma Foundation.-Вашингтон , 2000. — 286 с.
- 12. Буллок, М. Р. Хирургическое лечение черепно-мозговой травмы / М. Р. Баллок, Р. Чеснат, Дж. Гаджар и соавт. // Фонд мозговых травм, США. 2002.
- Г. Х. Хусейнова. Макроскопическая и микроскопическая характеристика почек белых беспородных крыс после тяжелой черепно-мозговой травмы. //Вестник врача. – 2021. № 1 (98). - С. 108 -111.
- 14. Хусейнова Г.Х. _ Оценка почек при черепно-мозговой травме. Журнал природных средств правовой защиты. // Том. 22, № 1(2), (2021).
- 15. Хусейнова Г.Х. _ Влияние лекарственных препаратов на поведенческие реакции животных посттравматического периода. // Новый день в медицине. 2021. № 2 (34/1). С. 88 -91.
- 16. Хусейнова Г.Х. _ Результаты морфологических особенностей строения почек после тяжелой черепно -мозговой травмы. // Американский журнал медицины и медицинских наук 2021. № 11 (4): 293-296.
- 17. Хусейнова Г.Х., Тешаев Ш. Ј. Поведенческие реакции белых нескучных крыс за счет черепно -мозговой травмы, вызванной дорожно-транспортным происшествием. // Проблемы биологии и медицины. 2021. № 2 (127). С. 219 220.





- 18. Хусейнова Г.Х., Тешаев Ш.Ж Морфологические особенности почек в условиях эксперементальной черепно-мозговой патологии. // Проблемы биологии и медицины. 2021. № 1 (125). С. 151 -153.
- 19. Хусейнова Г.Х., Тешаев Ш.Ж. Сравнительная характеристика морфометрических параметров почек при различных фазах черепномозговой инфекции. // Новый день в медицине. – 2020. № 2/1(30/1). - С. 101-103.
- 20. Хусейнова Г.Х., Тешаев Ш.Ж. Морфологические особенности почек в условиях экспериментальной черепно-мозговой тревоги. // Проблемы биологии и медицины. 2021. № 1 (125). С. 151 -153.
- 21. Хусейнова Г.Х., Тешаев Ш.Ж., Хаятова М.Форфометрические параметры щитовидной железы и фзическое развитие . // Новый день в медицине. 2020. № 2/1(30/1). С. 72 -75.
- 22. Хусейнова Г.Х., Файзиев Х.Б. Макроскопическая топография почек 3 месячных крыс после черепно-мозговой тяги. // Проблемы биологии и медицины 2021. № 2 (127). С. 221 223.

